

BONE AGE

*PA of the LEFT hand & wrist only

(Reference: *Radiographic Atlas of Skeletal Development of the Hand and Wrist*
by Greulich and Pyle)

**Clearly indicate the patient's chronological age in month and days for radiologist



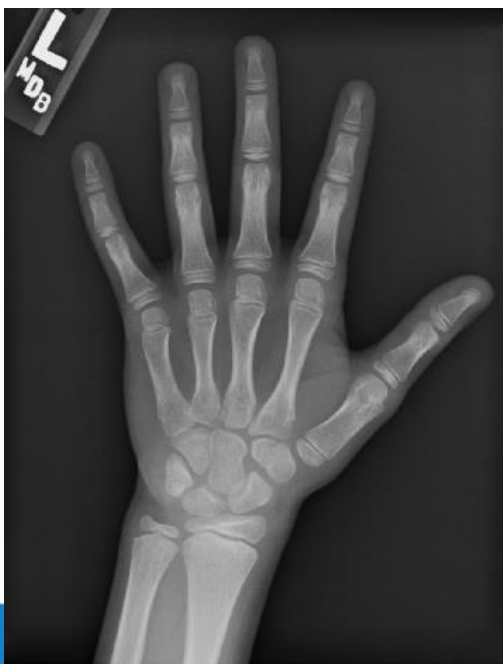

Age: 11 yrs. 1 month
DOB: 8-1-1999
Exam Date: 8-26-2010

11 yrs. August 1 to August 26 = 25 days
X 12 mos.
132 mos. Chronological age: 132 mos. 25 days