

CLAVICLE

*AP Clavicle with ARM IN EXTERNAL ROTATION

*AP Axillary Clavicle with 20-25° cephalic angle or with the patient in lordotic position



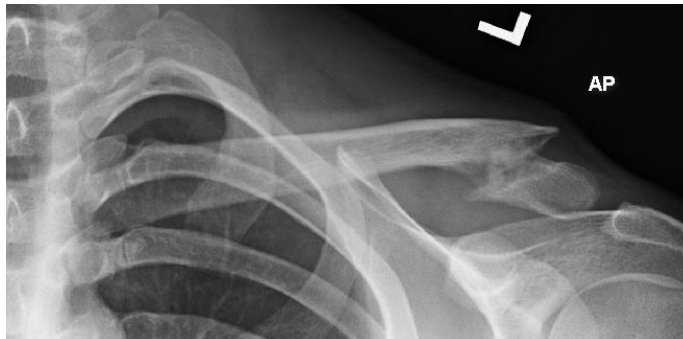

AP



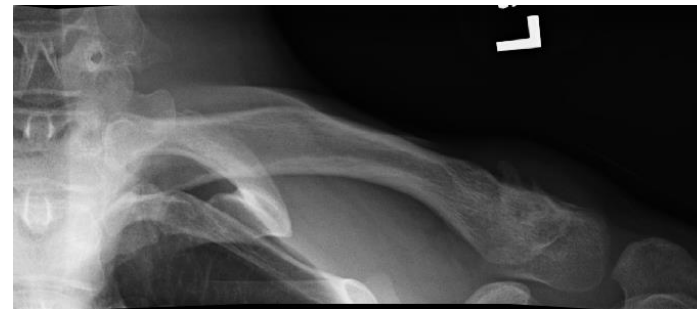

AP- AXIAL