

## FOOT – for toe injury see toe

\*AP with 10-15° angle toward heel, centering to base of 3<sup>rd</sup> metatarsal.

\*30-35° Internal Oblique

\*LATERAL, dorsiflex foot to 90° angle with leg

\*For weight bearing views, do an AP, Oblique and LATERAL Views

**PACS Presentation: AP/OBL- toes facing top of screen**

**LATERAL- plantar surface of foot down, as if standing**

**In all of the following scenarios, images must be taken with the patient bearing weight:**

- Referral is from a DPM or orthopedic physician
- Referral states “Flat Feet” as reason for exam



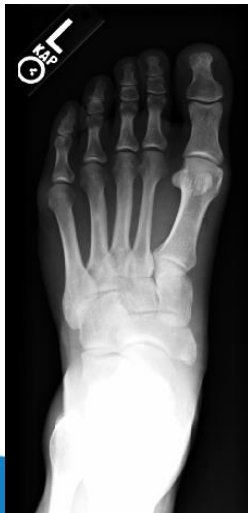

AP



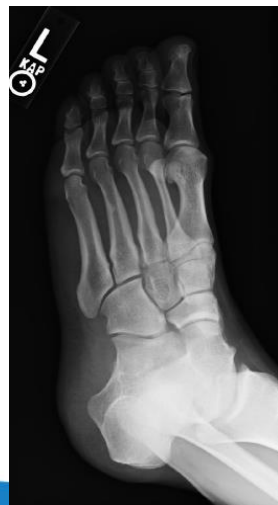

OBLIQUE



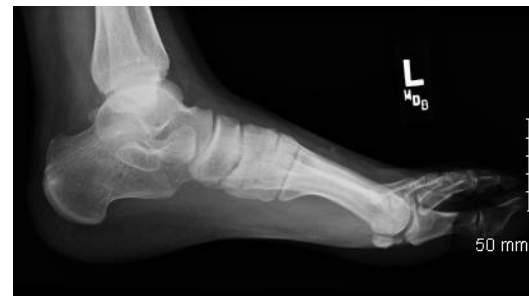

LATERAL